

FIG. 1

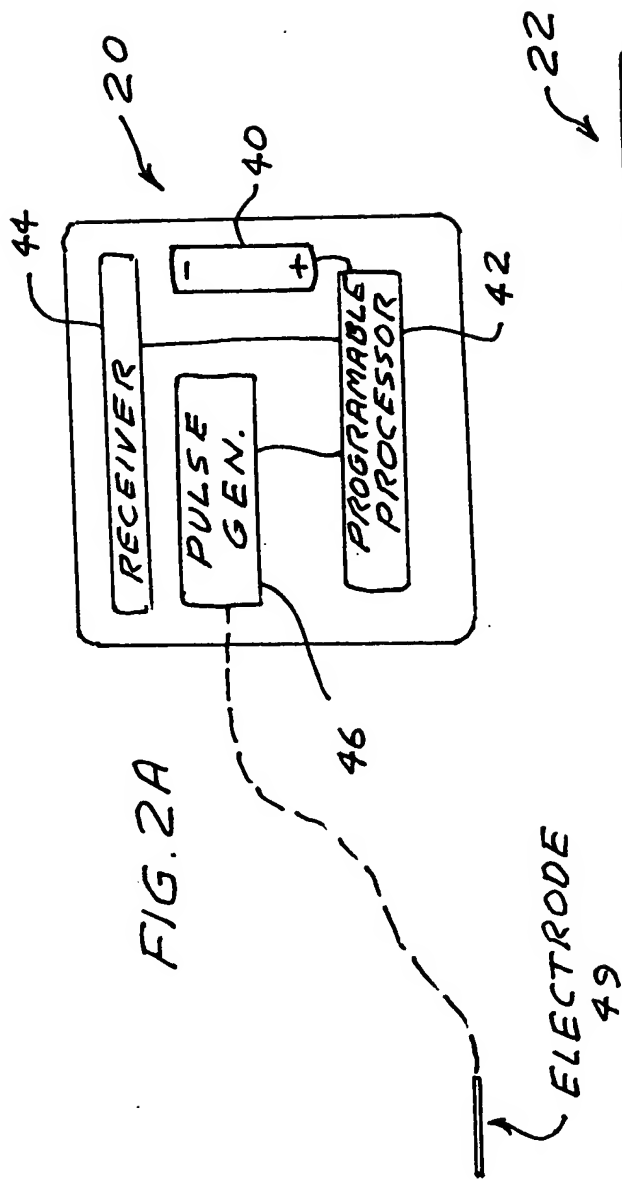

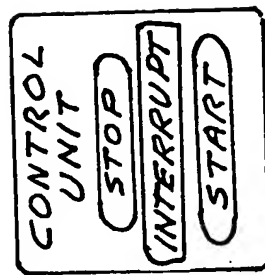

FIG. 2B

Time = 5-20 Minutes



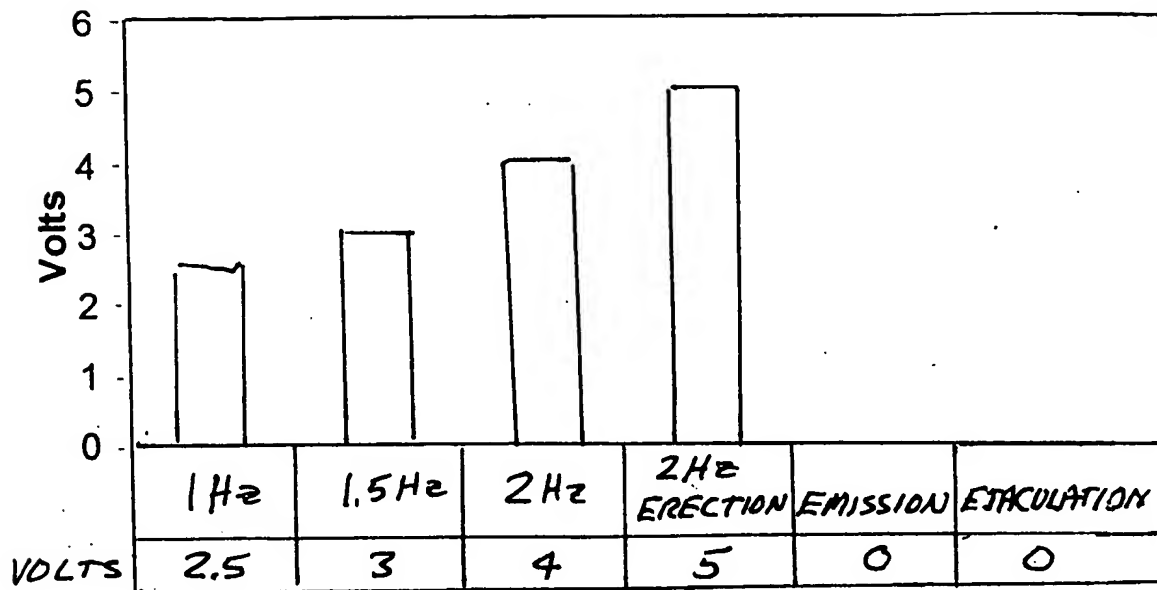

Pulse Width = 0.1 Seconds

FIG. 3A

Time = 5-20 Minutes



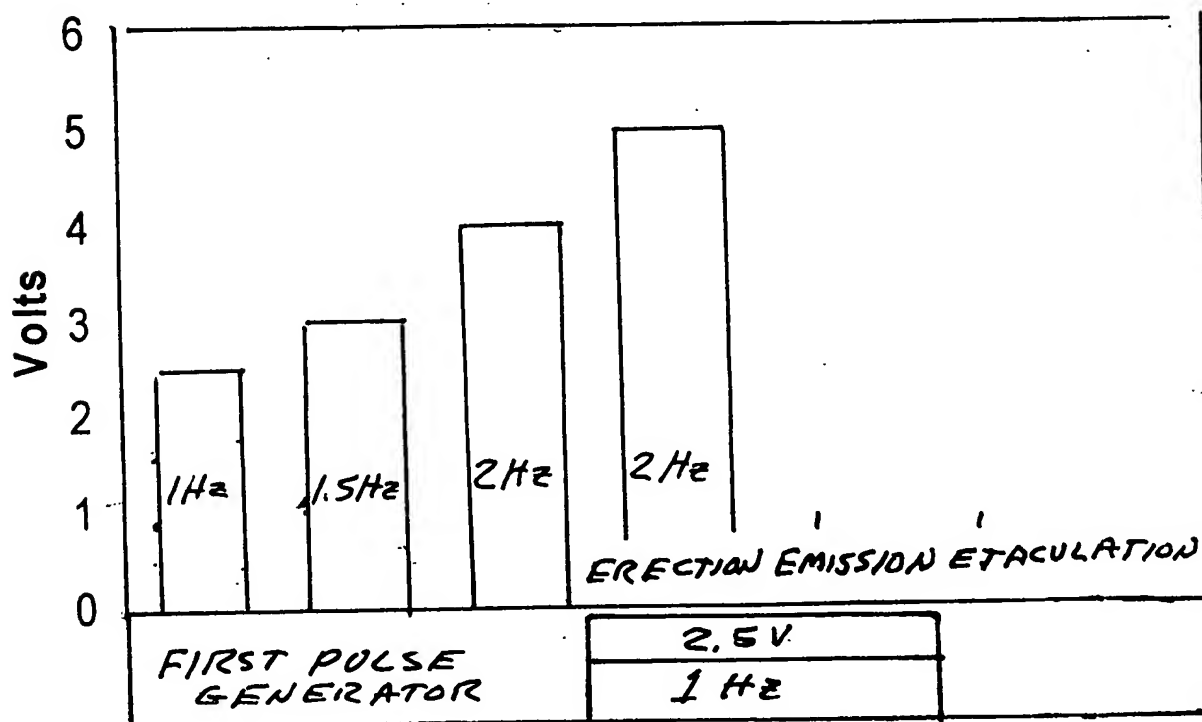

SECOND PULSE GENERATOR

FIG. 3B

FIG. 4A

PRIOR

ART

ANTERIOR  
ASPECT



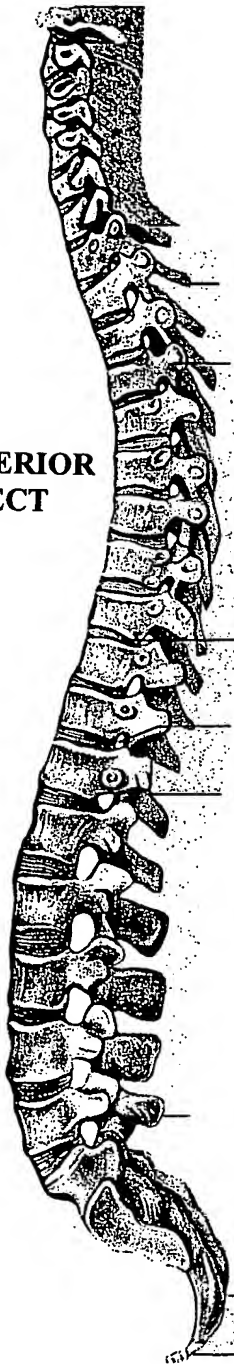

LEFT LATERAL VIEW

CERVICAL CURVATURE  
(CONCAVE)  
7 VERTEBRAE; C1-C7

SPINOUS  
PROCESS

TRANSVERSE  
PROCESS

THORACIC CURVATURE  
(CONCAVE)  
12 VERTEBRAE; T1-T12

INTERVERTEBRAL  
DISCS

INTERVERTEBRAL  
FORAMEN

LUMBAR CURVATURE  
(CONCAVE)  
5 VERTEBRAE; L1-L5

SACRUM (CONVEX)  
5 FUSED VERTEBRAE

COCCYX  
4 FUSED VERTEBRAE



ANTERIOR VIEW

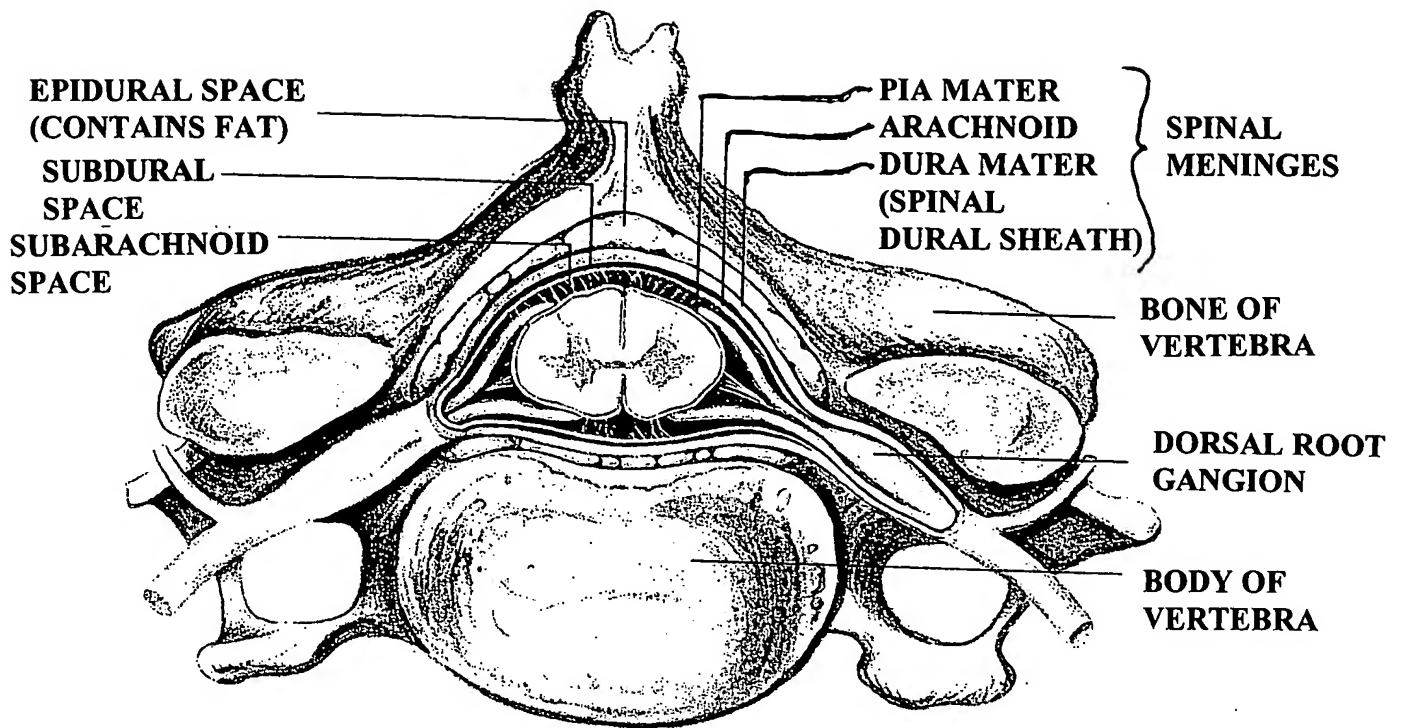

FIG. 4B  
PRIOR ART



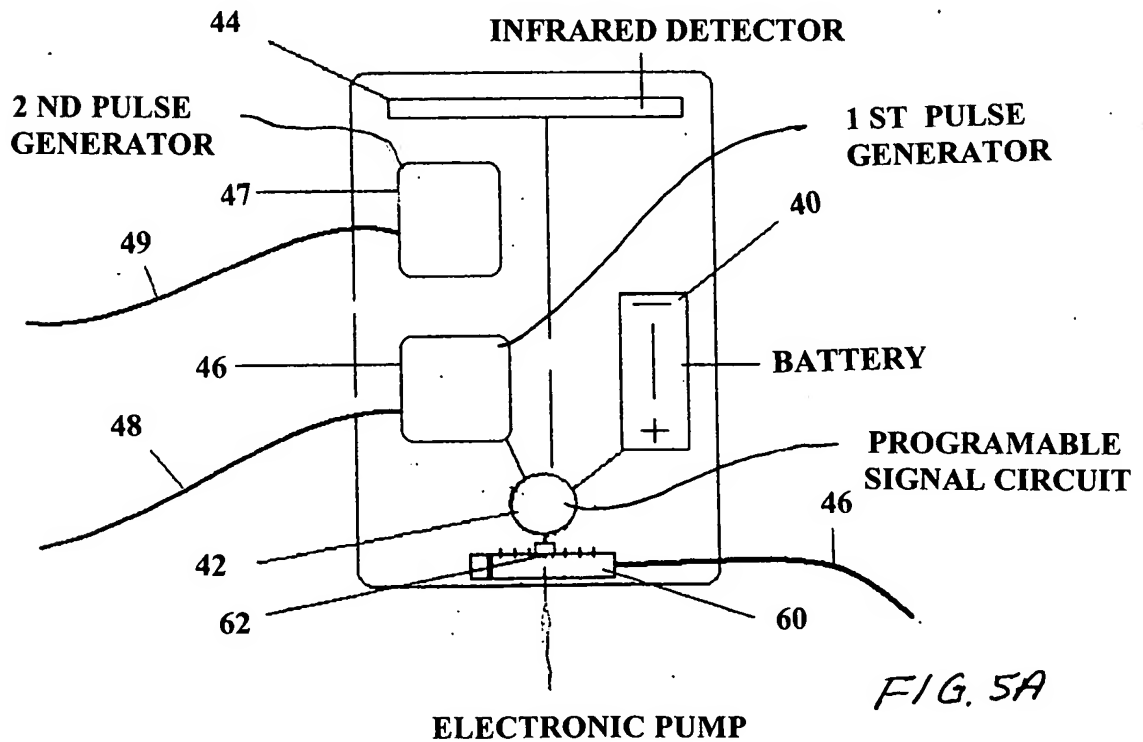

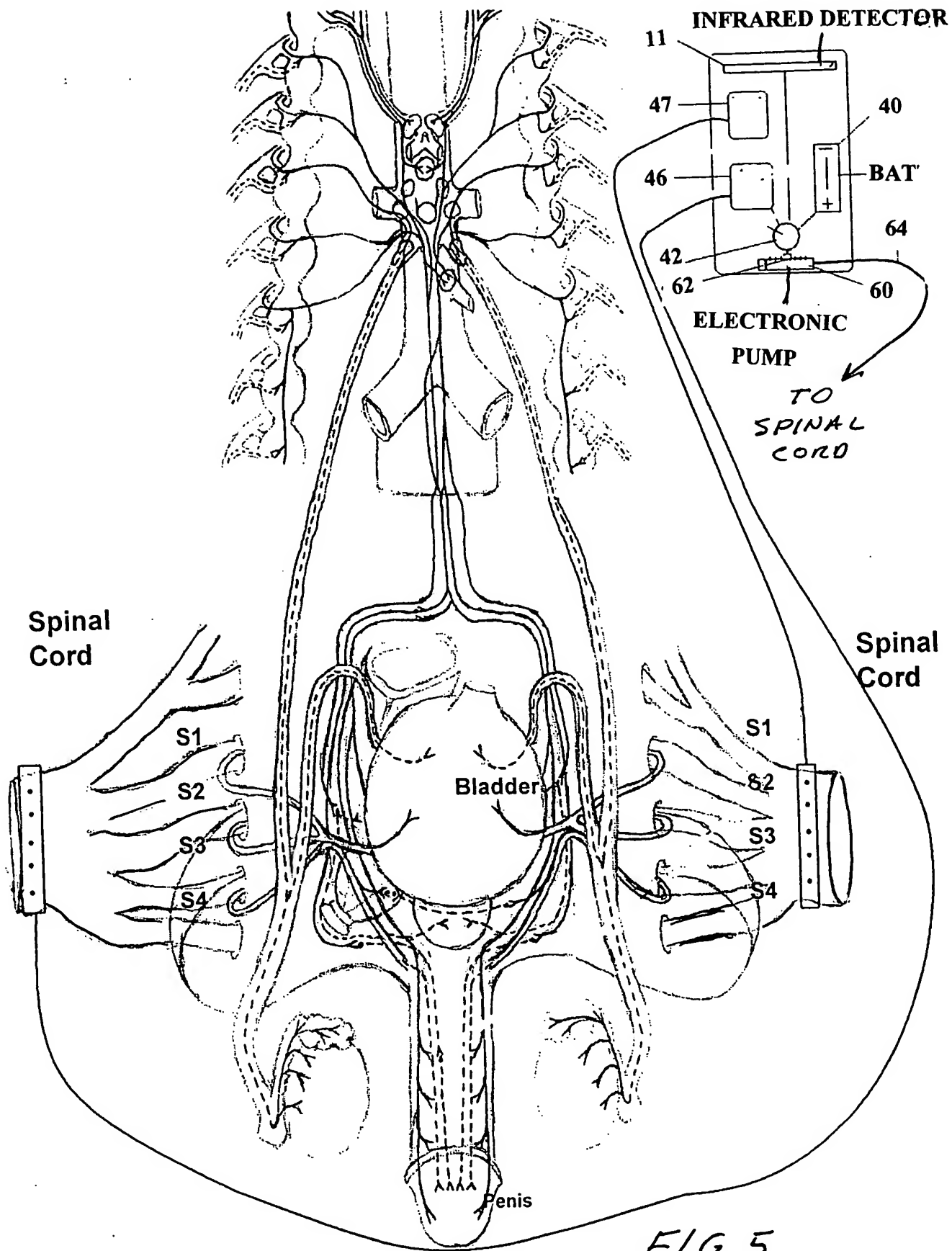

FIG. 5

